DOI: 10.18410/jebmh/2015/1077

ORIGINAL ARTICLE

STUDY OF AGE INCIDENCE AND SYMMETRY IN NON-TRAUMATIC AVASCULAR NECROSIS OF FEMORAL HEAD

D. Harinath¹, Krishna Gayathri G², B. Suresh³, M. Padmalatha⁴, O. Jojireddy⁵, Abdul Gafoor J⁶

HOW TO CITE THIS ARTICLE:

D. Harinath, Krishna Gayathri G, B. Suresh, M. Padmalatha, O. Jojireddy, Abdul Gafoor J. "Study of Age Incidence and Symmetry in Non-Traumatic Avascular Necrosis of Femoral Head". Journal of Evidence based Medicine and Healthcare; Volume 2, Issue 44, November 02, 2015; Page: 8018-8025, DOI: 10.18410/jebmh/2015/1077

ABSTRACT: INTRODUCION: Avascular necrosis of the femoral head is an increasingly common cause of musculoskeletal disability, and it poses a major diagnostic and therapeutic challenge. The aim of diagnostic imaging procedures in avascular femoral head necrosis is to provide the patient with a stage-adapted therapy. The aim of this paper is to present the age incidence and symmetricity of involvement of the non-traumatic avascular necrosis of femoral head. MATERIALS AND METHODS: This is a prospective observational study done during January 2013 to June 2013. The study included a total 30 patients referred to the Department of Radiology, Kurnool medical college, Kurnool, for X ray pelvis with both hips. 10 patients out of them were further investigated with MRI pelvis. **RESULTS:** More than half of the patients (72.6 %) were within the age groups 30-50 years with male to female ratio of about 4:1. 60% of patients showed bilateral involvement, 20 % showed right femoral head and 20 % showed left femoral head involvement. **CONCLUSION:** We conclude that disease affects mostly adults within their 3rd and 5th decade and majority of the patients are being men with bilateral involvement. Our study results are comparable with previous studies. Hence we recommend MRI both hips for early identification of AVN changes in asymptomatic contra-lateral hip or normal appearing hip on X-Ray.

KEYWORDS: Avascular necrosis of Femoral Head (AVN), age incidence, Symmetry, Plain Radiography, Magnetic Resonance imaging.

INTRODUCTION: Avascular necrosis of the femoral head is an increasingly common cause of musculoskeletal disability, and it poses a major diagnostic and therapeutic challenge. Although patients are initially asymptomatic, AVN usually progresses to joint destruction, requiring total hip replacement, usually before the fifth decade.^{1,2,3} The aim of diagnostic imaging procedures in avascular femoral head necrosis is to provide the patient with a stage-adapted therapy.⁴

AIMS AND OBJECTIVES: The aim of this paper is to present the age incidence and symmetricity of involvement of the non-traumatic avascular necrosis of femoral head.

MATERIALS AND METHODS: This is a prospective observational study done during January 2013 to June 2013. The study included a total 30 patients referred to the Department of Radiology, Kurnool medical college, Kurnool, for X ray pelvis with both hips. 10 patients out of them were further investigated with MRI pelvis.

Inclusion and Exclusion Criteria:

- 1. Both male and female patients of all age groups with hip pain.
- 2. The patients with history of trauma were excluded.

RESULTS: By performing an analysis on the ages of the 30 patients at the time of the study, we observed that more than half of the patients, about 22 patients (72.6 %) were within the age groups 30-50 years.

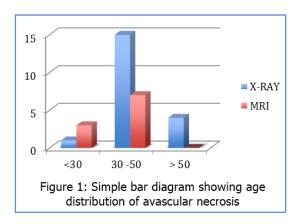

The study group was composed of 24 men and 6 women, resulting in a male to female ratio of about 4:1. The data we found was similar to that described in the literature, where it is considered that the femoral head avascular necrosis affects men, four times more frequently than women.

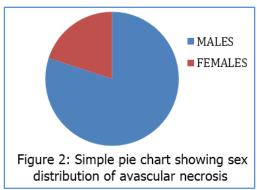

The study group was further divided according to symmetricity and stage of disease based on imaging findings.

In this study we observed that bilateral involvement at different stages is more common than unilateral involvement and more than half of the patients were diagnosed in the later stages of the disease.

Of the 30 patients we analyzed, 60% showed bilateral involvement, 20 % (6 patients) showed right femoral head and 20 % (6 patients) showed left femoral head involvement.

	Bilateral involvement	Right side	Left side
Pelvis Radiography	10	5	5
MRI pelvis	8	1	1
Total	18	6	6

DISCUSSION: The increase in the number of patients diagnosed with avascular necrosis of the femoral head has increased in recent years throughout the world due to widespread use of corticosteroid therapy and the increase in alcohol consumption and the high incidence of local trauma.

Avascular necrosis of bone results generally from corticosteroid use, trauma, pancreatitis, alcoholism, radiation, sickle cell disease, infiltrative disease (Gaucher's disease) and caisson's disease.¹

Avascular necrosis is characterized by osseous cell death due to vascular compromise. The site of necrosis is usually immediately below the weight bearing articular surface of the bone, most commonly at the anterolateral aspect of the femoral head⁵. Spontaneous resolutions of osteonecrosis of the femoral head can occur.⁶

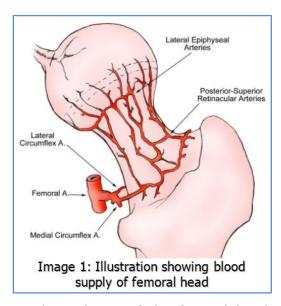

Illustration of the normal circulation of the femoral head, viewed from the posterior approach. The posterior-superior retinacular arteries provide the major blood supply to the epiphysis. They traverse the femoral neck and are contained within the joint capsule and give rise to the lateral epiphyseal vessels at the junction of the femoral head and neck. From there, they penetrate the femur and supply the femoral epiphysis.⁷

IMAGING:

Plain Film Radiography:

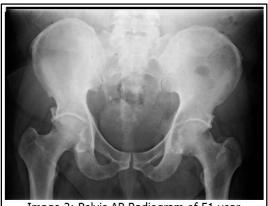

Image 2: Pelvis AP Radiogram of 51 year old male showing bilateral AVN

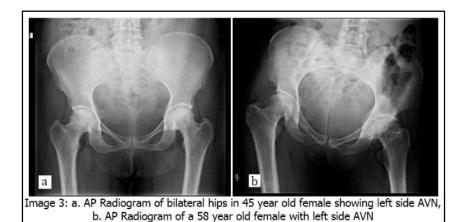

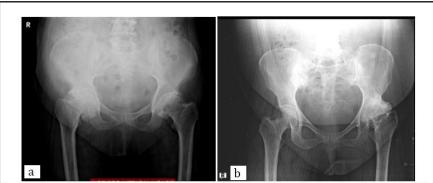

Image 4: a. AP radiogram of both hips in 65 year old female showing right side AVN b. AP radiogram of pelvis in 44 year old female with features of left side AVN

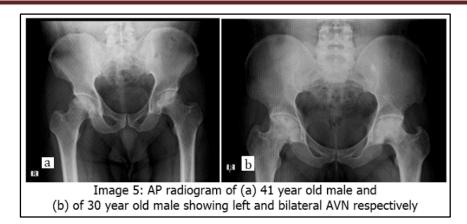

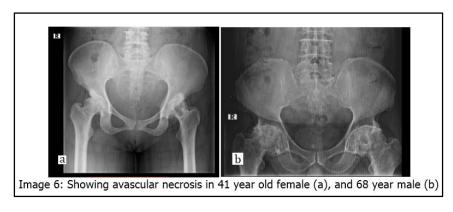

MRI: Magnetic resonance imaging is most sensitive, specific, and widely used diagnostic tool for avascular necrosis of femoral head. It is also useful for follow up after treatment. Screening of asymptomatic, high-risk patients may enable early intervention. In the early stages of the disease, there may not be any alteration of the normal signal intensity of the femoral head.⁸

The first sign of AVN is nonspecific diffuse areas of decreased signal intensity seen in the normally high-signal-intensity fatty marrow on T1-weighted images. Focal findings along the anterosuperior aspect of the femoral head are more specific: low signal-intensity bands or lines within the femoral head are seen surrounding the area that corresponds to ischemic bone on T1-and T2-weighted images. The band is thick on T1-weighted images and is thinner and accompanied by a second, inner band of high signal intensity on T2-weighted images. The appearance on T2-weighted images is known as the "double-line sign" and is considered highly specific for AVN.⁹

The MRI staging classification of Mitchell et al. describes four classes of AVN based on the signal characteristics within the center of the lesion on T1 and T2-weighted images.¹⁰

Class T1W T2W Definition:

- A. Bright Intermediate "fat" signal.
- B. Bright Bright "blood"signal.
- C. Intermediate Bright "fluid or edema".
- D. Dark Dark "fibrosis" signal.

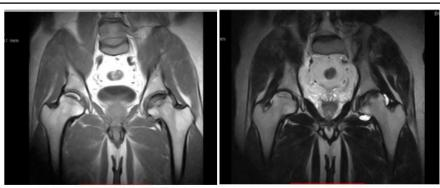

Image 7: Coronal T1W & T2W MR images in 41 year old male with bilateral AVN, class A lesion in right hip and class D lesion in left hip

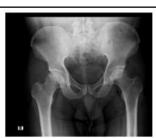

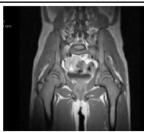

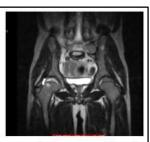

Image 8: Pelvic Radiogram, Coronal T1W and T2W MR images of a 13 year old male patient with bilateral AVN showing class B lesion on right side and class a lesion on left side

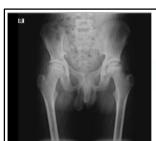

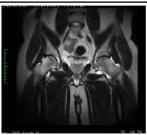

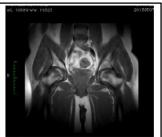

Image 9: Radiograph of both hips and coronal T1W & T2W images in a 13 year old male with bilateral AVN,

Class C lesion on both sides

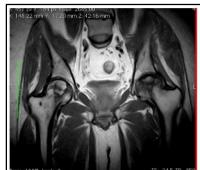

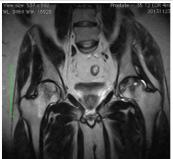

Image 10: Coronal T1W and T2W images of a 40 yr old male patient with bilateral AVN, class D lesion on both sides

CONCLUSION: Over the past years, the diagnosis of AVN has improved due to the use of MRI. Today MRI is the most sensitive diagnostic imaging procedure. We conclude that disease affects mostly adults within their 3rd and 5th decade and majority of the patients are being men with bilateral involvement.

Our study results are comparable with previous studies. Hence we recommend MRI of both hips for early identification of AVN changes in asymptomatic contra-lateral hip or normal appearing hip on X-Ray.

BIBLIOGRAPHY:

- 1. Zoia stoica, daniela dumitrescu, m. Popescu, ioana gheonea, mihaela gabor, n. Bogdan, Imaging of Avascular Necrosis of Femoral Head: Familiar Methods and newer Trends, Curr Health Sci J. 2009 Jan-Mar; 35(1): 23–28.
- 2. Diana kamal1, rodica trăistaru2, d. O.alexandru3, d. C. Grecu4, l. Mogoantă et al, epidemiologic study of avascular necrosis of the femoral head, current health sciences journal, Vol. 39, No. 3, July September 2013.
- 3. B. D. Mulliken, D. L. Renfrew, R. A. Brand, and C. G. Whitten. The prevalence and natural history of early osteonecrosis (ON) of the femoral head. Iowa Orthop J. 1994; 14: 115–119.
- 4. Reppenhagen S, Kenn W, Reichert J, Raab P, Eulert J, Nöth U. Imaging of avascular necrosis of the femoral head in adults. Orthopade. 2007 May; 36(5): 430, 432-4, 436-40.
- 5. David S. Levey, M.D. AVN of the Hip. MRI Web Clinic November 2005.
- 6. EDWARD Y. CHENG, MD, ISSADA THONGTRANGAN, MD, et al, Spontaneous Resolution of Osteonecrosis of the Femoral Head. TH E JOURNAL OF BONE & JOINT SURGERY JBJS.ORG VOLUME 86-A, NUMBER 12, DECEMBER 2004.
- 7. DIANA KAMAL1, D. O. ALEXANDRU, C. K. KAMAL1, C. T. STREBA1, D. GRECU, L. MOGOANTĂ. Macroscopic and microscopic findings in avascular necrosis of the femoral head. Rom J Morphol Embryol 2012, 53(3): 557–561.
- 8. Aiello MR, Chew FS, Imaging in avascular necrosis of the femoral head, available at http://emedicine.medscape.com/article/386808, updated: May 25, 2011. Accessed May 30, 2012.
- 9. Madan V. Kulkarni, Robert R. Tarr et al, Potential Pitfalls of Magnetic Resonance Imaging in the Diagnosis of Avascular Necrosis. J NucÃ-Med 28:1052-1054, 1987.
- Javier Beltran, MD, Leigh J. Herman, MD et al, Femoral Head Avascular Necrosis: MR Imaging with Clinical-Pathologic and Radionuclide Correlation. Radiology 1988: 166: 215-220.

AUTHORS:

- 1. D. Harinath
- 2. Krishna Gayathri G.
- 3. B. Suresh
- 4. M. Padmalatha
- 5. O. Jojireddy
- 6. Abdul Gafoor J.

PARTICULARS OF CONTRIBUTORS:

- Assistant Professor, Department of Radiodiagnosis, Kurnool Medical College, Kurnool, A. P.
- Senior Resident, Department of Radiodiagnosis, Kurnool Medical College, Kurnool, A. P.
- 3. Assistant Professor, Department of Radiodiagnosis, Kurnool Medical College, Kurnool, A. P.
- Assistant Professor, Department of Radiodiagnosis, Kurnool Medical College, Kurnool, A. P.

- Professor and HOD, Department of Radiodiagnosis, Kurnool Medical College, Kurnool, A. P.
- 6. Professor, Department of Radiodiagnosis, Kurnool Medical College, Kurnool, A. P.

NAME ADDRESS EMAIL ID OF THE CORRESPONDING AUTHOR:

Dr. D. Harinath,
Assistant Professor,
Department of Radiodiagnosis,
Kurnool Medical College, Kurnool, A. P.
E-mail: drharinath83@gmail.com

Date of Submission: 16/10/2015. Date of Peer Review: 17/10/2015. Date of Acceptance: 24/10/2015. Date of Publishing: 29/10/2015.